



A Case Series of Patients Who Underwent Laparoscopic Extraperitoneal Radical Prostatectomy with the Simultaneous Implant of a Penile Prosthesis: Focus on Penile Length Preservation

Nicola Mondaini¹, Tommaso Cai², Enrico Sarti¹, Gaia Polloni³, Andrea Gavazzi¹, Duccio Conti⁴, Andrea Cocci⁵, Maarten Albersen⁶, Gianmartin Cito⁵, Riccardo Bartoletti⁷

¹Department of Urology, Santa Maria Annunziata Hospital, Florence, ²Department of Urology, Santa Chiara Regional Hospital, Trento, ³Psychologist, Como, ⁴Department of Anaesthesiology, Santa Maria Annunziata Hospital, ⁵Department of Urology, University of Florence, Florence, Italy, ⁶Department of Urology, University Hospitals Leuven, Leuven, Belgium, ⁷Department of Translational Research and New Technologies, University of Pisa, Pisa, Italy

Purpose: There are many grey areas in the field of penile rehabilitation after radical prostatectomy (RP). The preservation of the full dimensions of the penis is an important consideration for improving patients' compliance for the treatment. We present the first case series of patients treated by laparoscopic extraperitoneal RP and simultaneous penile prosthesis implantation (PPI) in order to preserve the full length of the penis and to improve patients' satisfaction.

Materials and Methods: From June 2013 to June 2014, 10 patients underwent simultaneous PPI (with an AMS InhibiZone prosthesis) and RP. Patients were evaluated by means of urological visits, questionnaires, and objective measurements before surgery, at discharge from the hospital, on postoperative days 21 to 28, each 3 months for the first year, and each 6 months thereafter. The main outcome measures were biochemical recurrence-free rate, penile length, and quality of life.

Results: Ten patients (mean age of 61 years; completed the study follow-up period (median, 32.2 months). No difference was found between the time of surgery and the 2-year follow-up evaluation in terms of penile length. The pre-surgery 36-Item Short Form Health Survey (SF-36) median score was 97. Patients were satisfied with their penile implants, and couples' level of sexual satisfaction was rated median 8. The median postoperative SF-36 score was 99 at 3 months follow-up.

Conclusions: Laparoscopic extraperitoneal RP surgery with simultaneous PPI placement seems to be an interesting possibility to propose to motivated patients for preserving the length of the penis and improving their satisfaction.

Keywords: Erectile dysfunction; Penile prosthesis; Prostatectomy; Prostatic neoplasms; Quality of life

This is an Open Access article distributed under the terms of the Creative Commons Attribution Non-Commercial License (<http://creativecommons.org/licenses/by-nc/4.0>) which permits unrestricted non-commercial use, distribution, and reproduction in any medium, provided the original work is properly cited.

INTRODUCTION

There are many grey areas in the field of penile re-

habilitation after radical prostatectomy (RP). For this reason, the recovery of spontaneous erectile function after RP remains a challenge for physicians [1]. Even

Received: Sep 27, 2017 **Revised:** Nov 21, 2017 **Accepted:** Nov 21, 2017 **Published online** Jan 26, 2018

Correspondence to: Andrea Cocci <https://orcid.org/0000-0003-0138-6294>

Department of Urology, University of Florence, Largo Brambilla 3-50134 Firenze San Luca Nuovo Padiglione 16 Settore C Piano II, Florence, Italy.

Tel: +39-335-6246779, **Fax:** +39-055-2758014, **E-mail:** cocci.andrea@gmail.com

if oral phosphodiesterase type 5 inhibitors (PDE5i) are the first-line therapy for erectile function recovery, no gold-standard oral treatment has been approved. Many schedules with various timing and dosage parameters have been proposed and used with different results in terms of efficacy and patients' compliance [2]. Nonetheless, approximately 15% to 80% of all patients undergoing RP do not respond to oral treatment for erectile dysfunction (ED) and require intracavernous therapies [3]. On one hand, the clinical efficacy of intracavernous therapy has been demonstrated in the setting of rehabilitation after RP, and it is one of the most commonly used approaches [2]; on the other hand, a significant number of patients treated with intracavernous therapy show sub-optimal compliance [3], and a third of patients dropped out from the treatment [4]. The failure of spontaneous erectile function recovery is caused by penile fibrosis and penile shortening [5]. In such cases, implanting a prosthesis is the only possible treatment option for recovering the patient's penile erection and restoring the patient's sexual quality of life (QoL). In most cases, a penile prosthesis implant is usually placed at least 2 to 3 years after RP, when the corpus cavernosum fibrosis associated with functional inactivity has already irreversibly damaged the erectile tissue. For this reason, about 20% to 30% of patients consider their penile implants to be "unsatisfactory" [6,7]. To overcome this issue, Khoudary et al [8] performed the first simultaneous placement of a penile prosthesis during open RP in 1997, aiming at an early return to sexual function. This procedure has been performed without any impact on oncological outcomes and without significant adverse effects. Herein, we describe a case series of patients who underwent laparoscopic extraperitoneal RP combined with simultaneous penile prosthesis implantation (PPI) and evaluate the impact of this treatment strategy on preserving the full dimensions of the penis and improving patients' sexual QoL.

MATERIALS AND METHODS

1. Study population and study schedule

In this retrospective study, we evaluated a series of 10 patients who underwent simultaneous PPI and RP between June 2013 and June 2014. All clinical, anamnestic, and demographic data were collected at the time of surgery. Moreover, data regarding QoL and sexual

function were collected using dedicated questionnaires. All procedures were performed according our standard practice. All patients and their partners underwent sexual counselling with a clinical sexologist, both before surgery, in order to assess their motivation to undergo such a procedure, and after surgery, in order to investigate their level of satisfaction with the results.

The present study was based on a case series of patients who had received a similar treatment and whose medical records, treatment exposures, and outcomes were analysed retrospectively, with a descriptive analysis only. The study was conducted in line with the STROBE statement (<http://www.strobe-statement.org>) [9]. Due to the retrospective nature of the study and the fact that fosfomycin trometamol has been approved for the treatment of urinary tract infections in Italy, the study did not require approval by the local ethics committee. Nevertheless, our study was conducted in line with the Good Clinical Practice guidelines and the ethical principles laid down in the latest version of the Declaration of Helsinki.

2. Data collection

All patients were evaluated at outpatient visits with penile measurements and questionnaires which were administered, before surgery, at discharge from the hospital, on postoperative days 21 to 28, each 3 months for the first year, and each 6 months thereafter. Moreover, at the time of surgery, the following parameters were recorded: the patient's and partner's age, the Charlson comorbidity index, preoperative prostate-specific antigen levels, Gleason score, penile length, clinical prostate cancer stage (through an abdominal computed tomography [CT] scan and skeletal scintigraphy), estimated blood loss, visual analogue scale (VAS) pain scores, analgesic use, duration of hospital stay, and surgical complications. Moreover, surgical complications were recorded according to the Clavien-Dindo classification.

3. Penile length measurements

Penile length was evaluated through a manual measurement of the fully stretched penis in the flaccid state. The length was obtained from the pubis to the tip of the penis. All measurements were made in centimetres.

4. Questionnaires

Patients completed dedicated questionnaires for patient satisfaction and the 36-Item Short Form Health Survey (SF-36) questionnaire [10]. Patient satisfaction was evaluated using patient-reported outcomes (PROs) [11]. Patients' QoL was measured using an Italian version of the SF-36 Health Survey, a test particularly suitable for chronic conditions. Moreover, a year after surgery, patients and their partners were also asked to rate their level of sexual satisfaction on a scale of 1 to 10, with 1 meaning "completely unsatisfactory" and 10 meaning "maximum level of satisfaction." We decided to use the PROs tool instead of the International Index of Erectile Function questionnaire because the aim of the present study was to evaluate the impact of laparoscopic extraperitoneal RP with simultaneous PPI on patients' satisfaction.

5. Inclusion and exclusion criteria

For the present study, we selected all patients who had an indication for nerve-sparing/non-nerve-sparing RP who underwent simultaneous PPI (combination procedure), pre-existing ED, a contraindication for PDE5i or previously documented non-response to PDE5i, and a stable relationship for at least 6 months. Moreover, we selected only patients who failed or declined to use intracavernous therapies.

6. Surgical procedure

All laparoscopic RP procedures were performed by a single experienced uro-oncological surgeon (RB). All penile prostheses were placed by a single surgeon with high-volume experience in PPI surgery (NM) [8]. Upon conclusion of the prostatectomy, and after removing the prostate via access through a Hasson trocar, we manually positioned the reservoir. The pneumo-Retzius was re-determined and the positioning of the reservoir optimized between the bladder and pubis. We then made a penile-scrotal incision, and isolated the internal inguinal ring with a blunt incision as far as the external fascia of the rectal-abdominal muscles that was crossed by fine-tip forceps, the path of which was simultaneously monitored from the laparoscopic access. The reservoir tube, previously plugged with a special titanium plug, was then dislocated to the penile-scrotal incision. The reservoir was then inflated and its location checked once again. A pelvic drain was positioned and removed on day 1. After ensuring haemostasis,

the implant was positioned. Initially, the 2 cylinders were positioned following bilateral cavernosotomy, followed by the pump at the level of the scrotum, and subsequent connection of the tubing. The prosthesis was then almost fully activated for the first 24 hours with a compressive bandage. All patients stayed for 4 hours in a nurse-operated recovery room [12]. The drain was removed on day 1 and patients were discharged from the hospital on day 4. On day 10, retrograde and voiding cystography was carried out after removing the bladder catheter. Activation of the prostheses took place between day 21 and day 28. All steps of the procedure are presented in Figure 1.

7. Ethical considerations

The present study was conducted as a consecutive case series, in which patients who received a similar treatment were followed and all outcomes were recorded and analysed. Even though the case series had a descriptive study design, the local ethical committee was informed about the study.

RESULTS

Ten patients, with a median age of 61 years (range, 56–65 years), underwent laparoscopic extraperitoneal RP with simultaneous PPI by a single urologist (NM) in the study period and completed follow-up. Their respective partners had a median age of 50 years (range, 27–61 years). All clinical, laboratory, and demographic characteristics at the time of surgery are displayed in Table 1.

1. Surgical complications

According to the Clavien-Dindo classification, 1 patient reported a severe complication: migration of the reservoir into the bladder, which was resolved without prosthesis removal. This complication occurred even though the reservoir had been placed under vision. A CT scan was carried out, and it demonstrated a lesion on the superior wall of the bladder due to a pressure ulcer formed by the reservoir near a bladder diverticulum. The reservoir was then removed from the bladder and changed through laparotomic access. The bladder wall was then repaired and a catheter was placed. After 7 days, the catheter was removed and the patient was discharged after cystography. No prosthesis infections occurred. Table 1 presents the duration of anal-



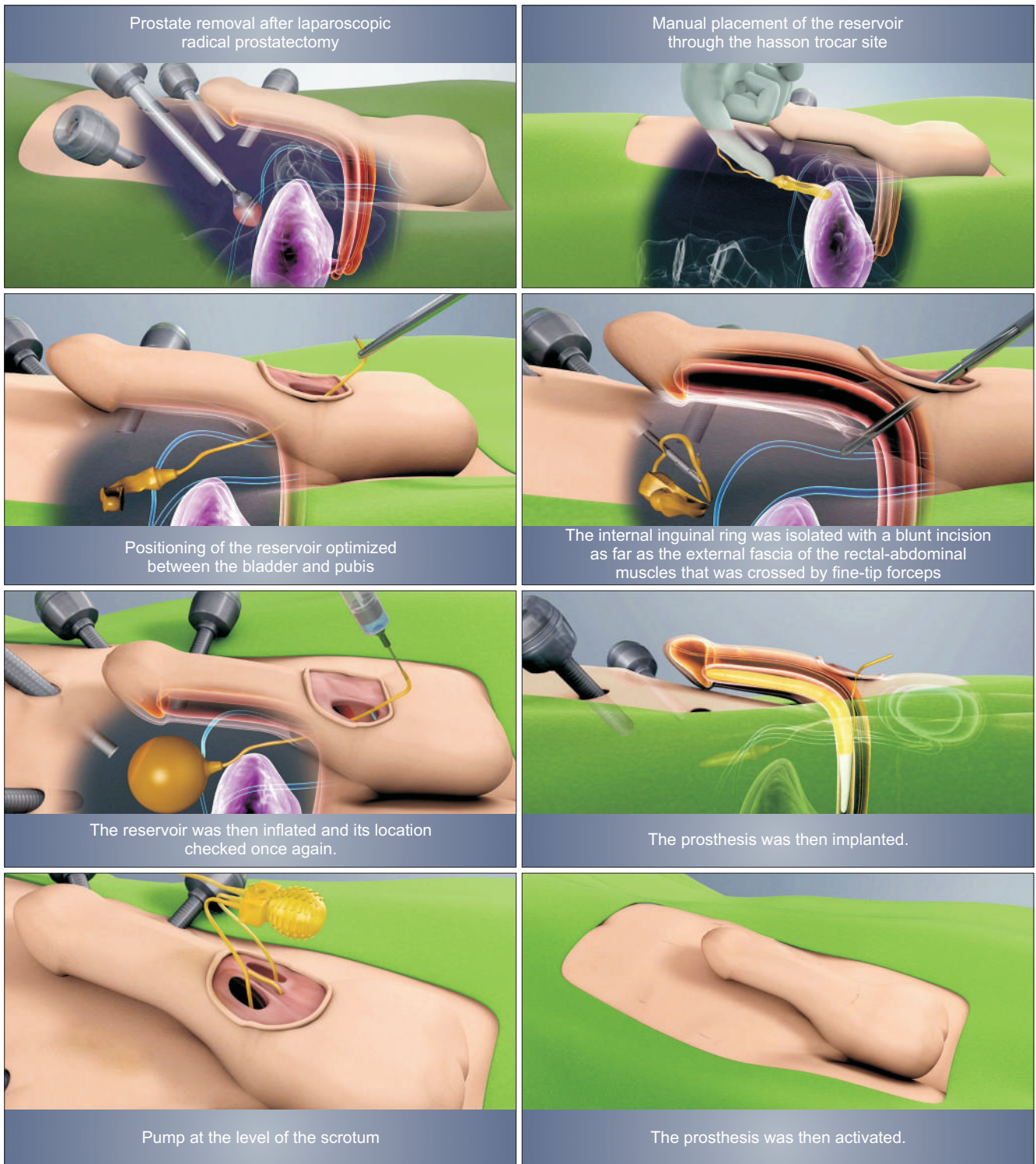

Fig. 1. Surgical procedure.

gesic therapy (1,000 mg tablets of paracetamol) and the median VAS scores during hospitalization.

2. Oncological outcomes

Over a median follow-up of 32.2 months (range,

26–38 months), 7 patients were disease-free without adjuvant therapy, and 3 were on hormonal therapy; 2 of the latter group had to undergo radiotherapy after surgery (Table 1).

Table 1. Clinical, laboratory, and demographic characteristics

Characteristic	Value
Patients	10
Age (y)	61 (56–65)
PSA (pre-surgery)	9.3 (6.3–13.7)
Partner's age (y)	50 (27–61)
IIEF score	11 (9–14)
TNM+Gleason score	
T2c 3+3	2
T2c 4+4 (positive margins)	2
T2c 4+3	1
T2c 3+4	2
T2b 3+3	1
T2a 3+3	1
T3b 4+3	1
PSA (post-surgery) (36 mo)	0.03 (0.02–0.05)
Adjuvant therapy (No. of patients)	
Radiotherapy	2
Hormone therapy	3
Median follow-up (mo)	32.2 (26–38)
Charlson comorbidity index	5 (3–6)
Blood loss (mL)	350 (245–670)
VAS score	5 (4–7)
Analgesic use (d)	13 (6–21)
Hospital stay (d)	7 (6–23)

Values are presented as number only or median (range).
PSA: prostate-specific antigen, IIEF: International Index of Erectile Function, VAS: visual analogue scale.

3. Penile length at the time of surgery and at the follow-up visits

The median penile length at the time of the surgery was 9 cm. Post-surgery penile size measurements showed the preservation of the full dimensions of the penis compared to the preoperative measurements (Table 2). No statistically significant differences were found between the preoperative penile length measurements and the follow-up measurements (Table 2). Furthermore, a reduction of 0.5 cm was observed in only 20% of the patients, but no patients described having problems with their penile dimensions.

4. Quality of life evaluation

The pre-surgery SF-36 median value was 97 (range, 96–98). According to post-surgical sexual counselling with a clinical sexologist, all patients were satisfied with their penile implants, and the couples' level of sexual satisfaction was rated median of 8 (range, 7–10). The median post-surgery SF-36 score was 99 (range, 97–99) (Table 3). A statistically significant difference

Table 2. Post-surgery penile size measurements

Variable	Post-surgery penile size (cm)	p-value*
Intraoperative	9.0 (8.5–9.5)	-
30 d	9.5 (8.0–9.8)	0.27
3 mo	9.0 (8.1–9.7)	0.82
6 mo	9.0 (8.1–9.6)	0.81
12 mo	9.0 (8.0–9.7)	0.82
18 mo	9.0 (8.1–9.6)	0.81
24 mo	9.0 (8.2–9.7)	0.81

Values are presented as median (range).
*p-value statistically significant <0.005.

Table 3. Questionnaire and quality of life results at enrolment and post-surgery

Variable	Quality of life result	p-value*
SF-36		0.02
Pre-surgery (enrolment)	97 (96–98)	
Post-surgery	99 (97–99)	
Sexual satisfaction scale	8 (7–10)	0.02

Values are presented as median (range).
SF-36: 36-Item Short Form Health Survey.
*p-value statistically significant <0.005.

was found between the pre-surgery and post-surgery SF-36 scores ($p=0.02$) (Table 3).

DISCUSSION

1. Main findings

Post-surgical ED is a risk factor in RP. In this case series, we aimed to evaluate the effects of simultaneous penile implant placement during RP on penile length, and observed interesting results that should be considered in future studies.

Our case series demonstrated that, in selected and very motivated patients, it is possible to perform laparoscopic extraperitoneal RP with simultaneous PPI, with few complications (10%) and with good level of satisfaction among patients and their partners.

2. Results in the context of previous reports

In the 1990s, Clough et al. [13] suggested the integration of plastic surgery techniques with breast-conserving treatments for breast cancer. Conceptually, this approach was referred to as oncoplastic surgery, which aims at providing safe oncological treatment through careful preoperative planning and the incorporation of plastic surgery techniques, in order to obtain good

oncological control with favourable cosmetic results in cases of large breast volume and large tumours [14]. In the urological setting, RP offers an attractive opportunity for tumour removal, either as a form of definitive management or as the first step in multimodal therapy [1-15]. Furthermore, bilateral nerve sparing, usually carried out in low-risk cases of cancer, is often associated with an increased risk of positive surgical margins in patients with pathologic T2 disease during RP [16]. For this reason, patients who report ED even before surgical treatment should undergo non-nerve-sparing surgery. These 2 types of patients are the ideal candidates for simultaneous laparoscopic RP and PPI. The main goal of surgery is usually to achieve an oncological cure, regardless of the preservation of sexual function, which can be restored later by intracavernous therapies or by PPI [1]. In this context, Khoudary et al [8] performed a combination procedure of open non-nerve-sparing radical retropubic prostatectomy and placement of a penile prosthesis in 50 men. This group was compared with a group of 72 men who went RP alone during the same time interval. No significant differences were noted in the preoperative patient variables. The mean operative time for prosthesis insertion was 82 minutes, and the mean time to sexual intercourse was 12.7 weeks. No prosthesis infections occurred, with a mean follow-up of 1.7 years. Four men (8%) required revision of their inflatable penile prosthesis. There were no significant differences between the combination procedure and RP alone with regard to estimated blood loss, length of hospital stay, or analgesic use [8]. Men who chose the simultaneous placement of a penile prosthesis with RP reported greater overall QoL [9,17,18]. In our study, post-surgery penile size measurements showed the preservation of the full dimensions of the penis compared to the preoperative measurements. No prosthesis infections occurred, over a median follow-up of 32 months. In light of these results, laparoscopic extraperitoneal RP with simultaneous PPI could be proposed to selected and very motivated patients because:

- a) Medicated AMS InhibiZone (American Medical Systems, Inc. [AMS], Minnetonka, MN, USA) penile prostheses reduce the risk of prosthesis infections. Moreover, the extraperitoneal approach is preferable in order to keep the prosthesis reservoir located in a place with a low risk of infection;
- b) Simultaneous PPI preserves penile length; and

- c) The combined procedure reduces the duration of hospitalization and allows patients to quickly resume sexual activity. A faster return to a satisfactory sexual life could have a positive impact on QoL and on the couple's well-being.

3. Strengths and limitations of the study

Some aspects of this study should be taken into account, in particular the fact that all surgical oncological procedures were performed by a single dedicated surgeon and all prosthesis implantations were performed by the same surgeon with a high-volume experience. Moreover, the psychological counselling support and the involvement of the partner in the surgical decision-making process should be considered strengths of this study. The main limitation of this study is the fact that it was a consecutive case series. However, our findings could serve as a basis for planning future studies. The majority of our patients had low- or intermediate-risk cancers and they could have undergone complete nerve-sparing resection, which in experienced hands, does not result in high positive margin rates. However, all patients reported stable ED with no benefits from PDE5i or intracavernous therapy. For this reason, we did not consider this treatment strategy to be overtreatment. Finally, the inclusion of a psychologist in the patients' care should be considered a strength of this study. Psychological support during the PPI is a key means of improving adherence to the follow-up and overall outcomes.

4. Implications for clinical practice

We believe that laparoscopic extraperitoneal RP can be considered an optimal surgical technique that offers considerable safety margins for the simultaneous implantation of a tricomponent penile prosthesis, even though simultaneously performing 2 surgical procedures may increase the risk of complications. The hospitalization length is no longer than that required for normal surgery, and the additional costs of the prostheses can be easily amortized by avoiding the costs of a second surgical operation for the penile implant and avoiding the postoperative use of prostaglandins for penile erection.

The main complications of prostate cancer surgery are ED and urinary incontinence. Several patients received an artificial sphincter for urinary incontinence. The presence of a penile implant is not a contraindication.

tion for artificial sphincter implantation. The cuff can be placed through the perineal approach in the bulbar urethra or over the bladder neck in particular cases. The reservoir can be placed on the opposite site of the penile implant reservoir and the pump in the opposite part of the scrotum. This possibility should be taken into account in the management of these patients.

CONCLUSIONS

In our case series, simultaneous laparoscopic extraperitoneal RP surgery and PPI seemed to be an interesting option to propose to selected and very motivated patients.

Disclosure

The authors have no potential conflicts of interest to disclose.

Author Contribution

Principal investigator: Mondaini N. Analysis and interpretation of data: Cai T. Participating investigator: Sarti E, Gavazzi A, Conti D. Translation assistance: Polloni G. Clinical investigator: Cocci A. Reviewer: Albersen M, Cito G, Bartoletti R.

REFERENCES

- Heidenreich A, Bastian PJ, Bellmunt J, Bolla M, Joniau S, van der Kwast T, et al. EAU guidelines on prostate cancer. part 1: screening, diagnosis, and local treatment with curative intent-update 2013. *Eur Urol* 2014;65:124-37.
- Weyne E, Castiglione F, Van der Aa F, Bivalacqua TJ, Albersen M. Landmarks in erectile function recovery after radical prostatectomy. *Nat Rev Urol* 2015;12:289-97.
- Wang X, Wang X, Liu T, He Q, Wang Y, Zhang X. Systematic review and meta-analysis of the use of phosphodiesterase type 5 inhibitors for treatment of erectile dysfunction following bilateral nerve-sparing radical prostatectomy. *PLoS One* 2014;9:e91327.
- Gandaglia G, Suardi N, Cucchiara V, Bianchi M, Shariat SF, Roupret M, et al. Penile rehabilitation after radical prostatectomy: does it work? *Transl Androl Urol* 2015;4:110-23.
- Polito M, d'Anzeo G, Conti A, Muzzonigro G. Erectile rehabilitation with intracavernous alprostadil after radical prostatectomy: refusal and dropout rates. *BJU Int* 2012;110:E954-7.
- Gontero P, Galzerano M, Bartoletti R, Magnani C, Tizzani A, Frea B, et al. New insights into the pathogenesis of penile shortening after radical prostatectomy and the role of postoperative sexual function. *J Urol* 2007;178:602-7.
- Trost LW, Baum N, Hellstrom WJ. Managing the difficult penile prosthesis patient. *J Sex Med* 2013;10:893-906; quiz 907.
- Khoudary KP, DeWolf WC, Bruning CO 3rd, Morgentaler A. Immediate sexual rehabilitation by simultaneous placement of penile prosthesis in patients undergoing radical prostatectomy: initial results in 50 patients. *Urology* 1997;50:395-9.
- von Elm E, Altman DG, Egger M, Pocock SJ, Gøtzsche PC, Vandenbroucke JP; STROBE Initiative. The Strengthening the Reporting of Observational Studies in Epidemiology (STROBE) Statement: guidelines for reporting observational studies. *Int J Surg* 2014;12:1495-9.
- Gompertz P, Harwood R, Ebrahim S, Dickinson E. Validating the SF-36. *BMJ* 1992;305:645-6.
- Yang LY, Manhas DS, Howard AF, Olson RA. Patient-reported outcome use in oncology: a systematic review of the impact on patient-clinician communication. *Support Care Cancer* 2018;26:41-60.
- Mondaini N, Sarti E, Giubilei G, Gavazzi A, Costanzi A, Belba A, et al. Penile prosthesis surgery in out-patient setting: Effectiveness and costs in the "spending review" era. *Arch Ital Urol Androl* 2014;86:161-3.
- Clough KB, Kroll SS, Audretsch W. An approach to the repair of partial mastectomy defects. *Plast Reconstr Surg* 1999;104:409-20.
- Conti D, Ballo P, Buoncristiano U, Secchi S, Cecconi P, Buoncristiano M, et al. Clinical utility of an undersized nurse-operated recovery room in the postoperative course: results from an Italian community setting. *J Perianesth Nurs* 2014;29:185-90.
- Zucca-Matthes G, Manconi A, da Costa Viera RA, Michelli RA, Matthes Ado C. The evolution of mastectomies in the oncoplastic breast surgery era. *Gland Surg* 2013;2:102-6.
- Kang HW, Lee JY, Kwon JK, Jeh SU, Jung HD, Choi YD. Current status of radical prostatectomy for high-risk prostate cancer. *Korean J Urol* 2014;55:629-35.
- Preston MA, Breau RH, Lantz AG, Morash C, Gerridzen RG, Doucette S, et al. The association between nerve sparing and a positive surgical margin during radical prostatectomy. *Urol Oncol* 2015;33:18.e1-e6.
- Ramsawh HJ, Morgentaler A, Covino N, Barlow DH, DeWolf WC. Quality of life following simultaneous placement of penile prosthesis with radical prostatectomy. *J Urol* 2005;174:1395-8.